

Fig. 1: Normal skin

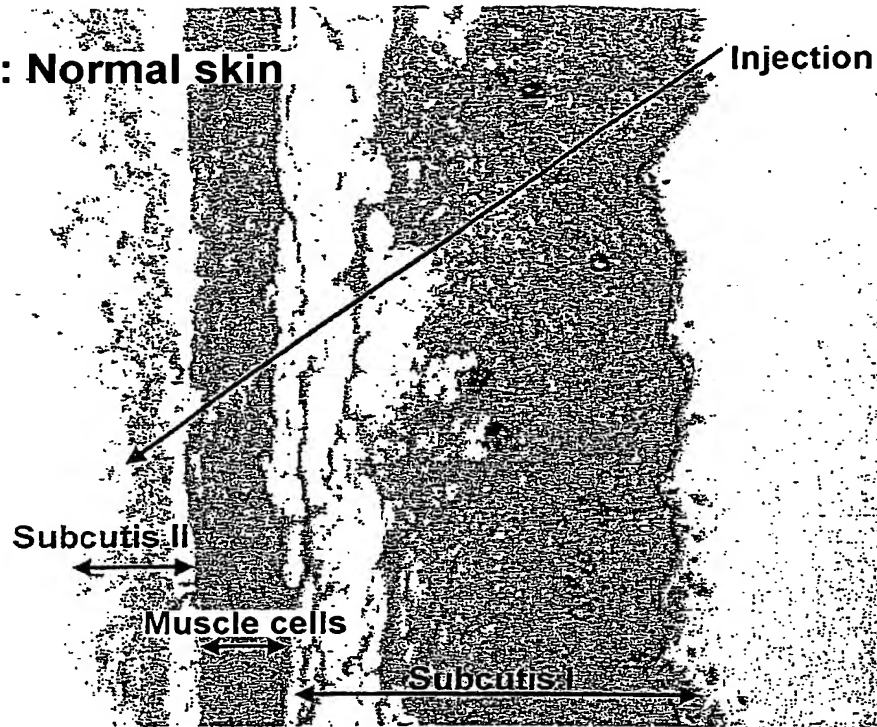

Fig. 2: Liposomes 203

Subcutis II

Muscle cells

Subcutis I



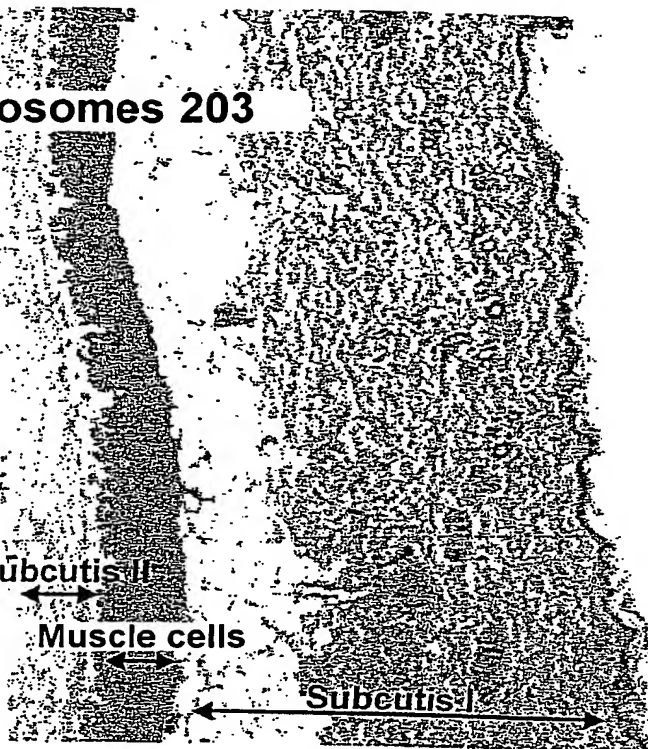

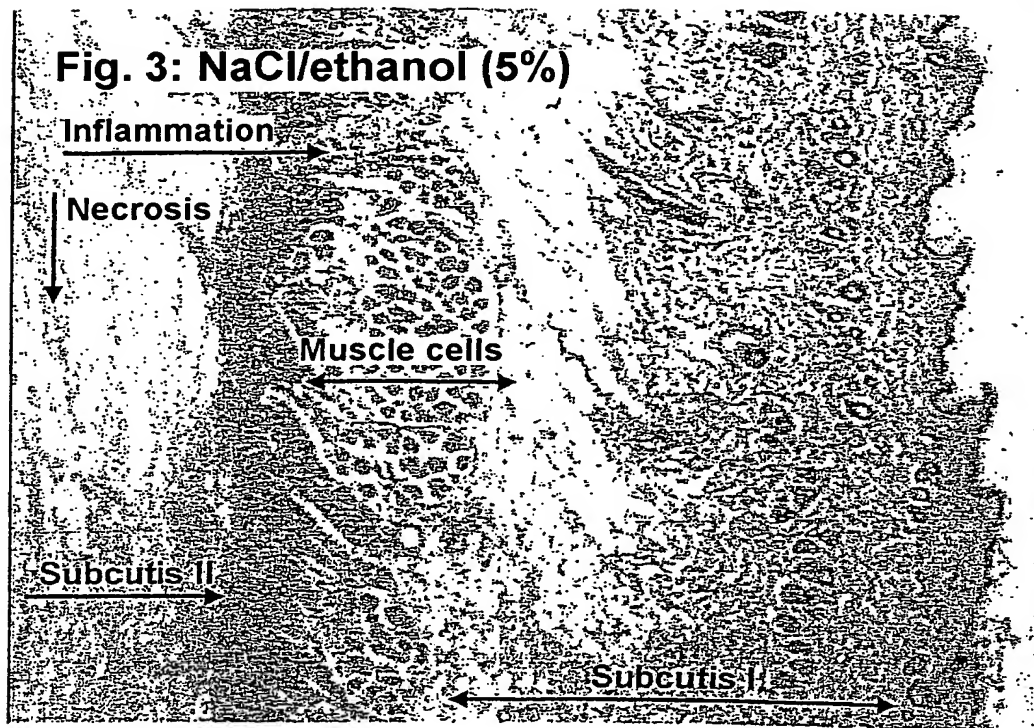

Fig. 4a

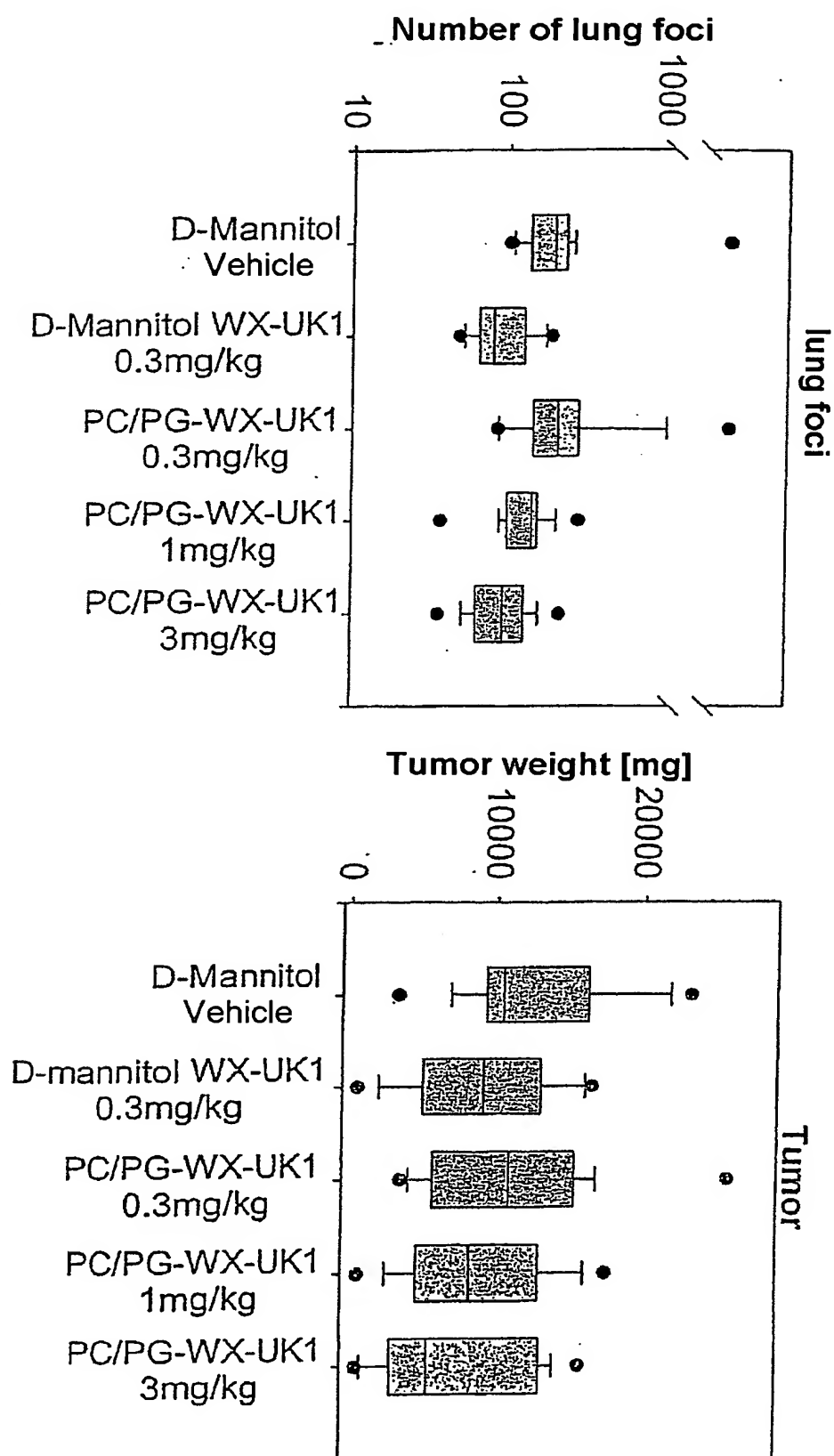

Fig. 4b

